

ISSN 2379-1039

# Generalised myoclonus post-stroke and rehabilitation: A case report

Kavitha Andiappan\*; Lydia Abdul Latif

## \*Kavitha Andiappan

Department of Rehabilitation Medicine, 12th floor, Menara Selatan, University Malaya, Medical Center, 59100, Kuala Lumpur, Malaysia

Phone: +6012 3897001, Fax: +603 79674766; Email: kavitha\_andiappan@yahoo.com

#### **Abstract**

Movement disorders are a rare recognised complication of stroke. Different types of hyperkinetic and hypokinetic movement disorders have been reported and can be seen after ischaemic and haemorrhagic strokes. Failure to address these involuntary movements poses a challenge for post- stroke intensive multidisciplinary rehabilitation. We would like to report on our experience and the challenges faced in the rehabilitation process of a patient with post stroke generalised myoclonus.

## **Keywords**

myoclonus post stroke; rehabilitation

## Introduction

Movement disorders are a recognised complication of stroke. Reported frequency of involuntary movements following a stroke ranges between 1-4% [1,2,3]. Although rare, many different varieties of abnormal movement can be found after a stroke either acutely or as a delayed sequel. They can be hyperkinetic (most commonly hemichorea–hemiballismus) or hypokinetic (most commonly vascular parkinsonism). Most are caused by lesions in the basal ganglia or thalamus but can occur with strokes at many different locations in the motor circuit [3]. Among these, myoclonus is one of the rarest form of movement disorder in patients with stroke [1]. Myoclonus is described as sudden, brief, shock like, involuntary movements caused by muscular contractions [4]. Post-stroke myoclonus has been so far reported to be focal or segmental with posterior circulation strokes, particularly midbrain, pontine and thalamic strokes [1,2]. However, no generalised myoclonus has been reported prior to this [1]. We would like to report of our experience and challenges faced in the rehabilitation process of a patient with generalised myoclonus following Anterior Cerebral Artery (ACA) territory stroke.

## **Case Report**

A 59 years old gentleman of no known medical illness initially presented to the hospital with one day history of sudden onset of left-sided limb weakness. The blood pressure upon presentation was 190/107 mmHg. 2 days prior to the presentation, he had what he described as a sudden twitching of the left lower limb lasting for about 5 minutes and resolved spontaneously. He was conscious and aware of the involuntary movement but was unable to control it. Upon presentation to the hospital, it was noted

that he had left upper motor neuron facial nerve palsy with left sided hemiparesis with a general muscle power of 4/5 according to the Medical Research Council (MRC) grading system on the left side. Glasgow Coma Scale (GCS) level was 15/15, full at all times. Computer Tomography (CT) scan of the brain showed less well defined hypodensity at the right centrum semiovale.

On the 2<sup>nd</sup> day, the left-sided weakness progressively worsened till it was dense flaccid left hemiparesis. There were also increasing occurrences of jerky movements of the left upper limb, abdomen and lower limb with each episode lasting 2 to 3 minutes each time without any loss of consciousness. Repeated CT scan of the brain showed early subacute right ACA territory infarct (Figure 1). Electroencephalogram (EEG) did not reveal any epileptic form discharges throughout the recording despite the fact that the patient had 1 episode of involuntary movement of the abdomen during the EEG procedure. He was diagnosed to have right ACA infarct with Epilepsia Partialis Continua (EPC). Antiepileptic agent, oral sodium valproate 400mg thrice a day, was initiated. The involuntary movements became less frequent with medication.

On the 10<sup>th</sup> day of admission, the patient was transferred to rehabilitation care to undergo active multidisciplinary rehabilitation. He was severely dependant on all aspects of personal activity of daily living at the point of transfer. Upon transfer, his involuntary movement increasingly became worse without any clouding of consciousness. They were described as jerky movements of the left upper limb lasting 2-3 minutes, each time occurring once every hour at average and resolving spontaneously. Over the next few days, the involuntary jerky movements progressively involved the right upper limb as well. A second antiepileptic agent, oral carbamazepine 200mg thrice a day, was added to the prescription. The addition of the antiepileptic medication managed to reduce the frequency of involuntary movement, but not significantly.

Intensive rehabilitation was unable to commence as the involuntary movement affected the patient physically, psychologically and emotionally. This condition caused deep frustration to him as it disturbed him in many ways including poor sleep. The psychological and emotional state of the patient caused low motivation and severe inattention during therapy sessions. His Patient Health Questionnaire-9 (PHQ-9) score was 14 indicating moderate depression for which he was started on sertraline, a Selective Serotonin Reuptake Inhibitor (SSRI). Furthermore, the therapists were not very comfortable in conducting therapy sessions at the gym in view of the given diagnosis of epilepsy and the frequent attacks. During this time comprehensive slow-stream rehabilitation approach was initiated focusing on general reconditioning to prevent deconditioning and further complications of immobilization which included nutrition optimization, proper bladder, bowel and skin care, cardiopulmonary training to improve cardiopulmonary function, proper positioning and joint protection strategies, attaining head and truncal control, hemiplegic shoulder joint protection and limb mobilization including stretching exercises to prevent contracture.

On the 23<sup>rd</sup> day post-stroke a repeat EEG revealed normal findings. The diagnosis was revised to post-stroke myoclonic jerk. The presentation of the patient was not in line with the clinical picture of EPC. EPC is characterized by focal motor clonic activity restricted to one body part recurring at fairly regular intervals lasting for a minimum of 1 hour. The EPC typically has unilateral involvement with evident postictal weakness [5,6]. Patient's EEG both times were normal and not suggestive of EPC.

Once the diagnosis was revised, oral clonazepam of 0.5 mg twice a day was initiated while simultaneously tapering off the antiepileptic medications. The involuntary movement of the upper limbs reduced drastically occurring very rarely (at an average of twice to thrice a week as reported by the patient). Once the myoclonic jerks were under control, the patient was able to be subjected to intensive inpatient multidisciplinary rehabilitation. He became more cheerful and motivated. His repeated PHQ 9 score was 0 and the antidepressant, sertraline was stopped. He progressed steadily thereafter during his rehabilitative course showing tremendous neurological and functional recovery. His Modified Barthel Index (MBI) score improved from 37 prior to rehabilitation to 52 indicating moderate level of dependency on discharge. His Trunk Control Test (TCT) also improved from 24 to 74 upon discharge suggesting improved truncal balance.

The patient was discharged home after 2 months of multidisciplinary rehabilitation. His progress and rehabilitation is continued and monitored as outpatient, focusing on community integration.

#### **Discussion**

The frequency of post-stroke abnormal movements has been estimated to vary between 1% and 4% of all strokes [1,2,3]. In a study based on the hospital stroke registry in Ecuador, South America, 3.7% of 1500 stroke patients developed post stroke movement disorder [2]. A review of the hospital based Lausanne Stroke Registry identified a prevalence of 1% and an estimated incidence of 0.08% per year [7]. These involuntary movement post stroke affects both sexes equally and the mean age at onset is typically in the sixth and seventh decades of life, but can range from early childhood to age 90 years [2,7]. Although a number of different locations within the brain have been identified to be responsible for abnormal movements when affected by stroke, the basal ganglia are most often implicated in post-stroke movement disorders. The basal ganglia circuitry involves direct and indirect pathways which act as a cortical feedback loop in which signals from the neo-cortex are relayed through the striatum, pallidum, and thalamus back to the cortex to control voluntary motor movements. Interruption of direct or indirect pathways by focal lesions may lead to movement disorders. Alternate theory suggests that the dysfunction of dopaminergic and Gamma-Aminobutyric Acid (GABA) ergic systems as a result of neuronal injury may lead to post-stroke movement disorders. In particular, GABA mediates the majority of fast inhibitory synaptic transmission in the Central Nervous System (CNS) and the alteration in the inhibitory mechanisms may explain the neuronal hyperexcitability that underlies some forms of myoclonus [8].

Myoclonus is one the form of post-stroke hyperkinetic movement disorder that has been rarely reported [3]. Myoclonus is a positive phenomenon described as a sudden, involuntary, brief, irregular, jerk-like synchronized muscle contractions in single or multiple muscle groups. So far only focal or segmental myoclonus has been reported in posterior circulation stroke particularly with lesions in midbrain, pontine, and thalamus [1,2]. This patient presented with generalised myoclonus occurring immediately following a right ACA territory stroke which had not been reported before [1]. The presence of generalised involuntary movement following unilateral brain infarct may be explained by the recent advances in functional brain imaging which suggests that although the histopathological hallmark of movement disorders are located in the basal ganglia, they can be caused by alterations within functional whole brain networks rather than localized neurodegeneration [9].

The treatment of myoclonus aims to enhance the deficient GABAergic inhibitory neurotransmission. The two most commonly used GABAergic drugs are clonazepam and sodium valproate. Other tried treatments include levetiracetam, piracetam, primidone and acetazolamide. Treatment should begin with a single agent although eventually several drugs in combination may be required. Clonazepam is effective in all types of myoclonus while sodium valproate is effective in cortical and subcortical myoclonus [10]. Piracetam and levetiracetam may be effective but both drugs should be used with caution in renal impairment [11]. Primidone can be tried but it causes drowsiness, confusion and falls. Acetazolamide is a carbonic anhydrase inhibitor that has been reported to be useful in the treatment of myoclonus because it is able to enhance the GABA effect and the GABA levels in brain however, acetazolamide necessitates electrolyte monitoring.

The timely diagnosis of myoclonus post-stroke is essential to facilitate intensive multidisciplinary rehabilitation. It is proven that early and intensive multidisciplinary rehabilitation in acute phase of stroke leads to improved functional outcomes. Myoclonus following a stroke is a hindering factor in initiation of intensive rehabilitation as it affects the physical, psychological and emotional state of a person as seen in our patient. Frequent myoclonic jerks affect the therapeutic exercises which is needed to promote motor recovery. It also interferes with the sleep hygiene which in turn affects the mood stability. In the process of identifying and managing the involuntary movements accordingly, our patient lost nearly 2 weeks of active rehabilitation. Therefore, the diagnosis of post-stroke movement disorder should always be considered in the event of involuntary movement post-stroke and treated accordingly in a swift manner which would facilitate early initiation of multidisciplinary rehabilitation leading to meaningful improvement in terms of motor recovery and functional outcomes.

## **Conclusions**

Although rare, many different varieties of abnormal movement can be found after a stroke. Presentation of these involuntary movements may differ from case to case and it is shown to delay the post-stroke active rehabilitation process. Timely diagnosis and prompt intervention of movement disorder post-stroke is essential to initiate an early intensive multidisciplinary rehabilitation programme facilitating motor recovery and favourable functional outcomes.

## **Figures**

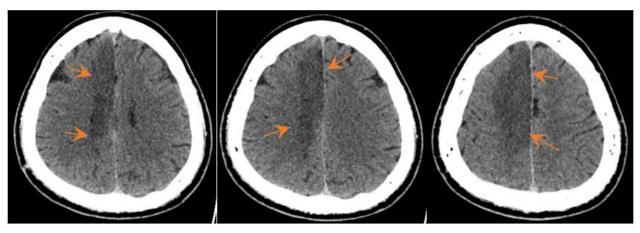

Figure 1: The arrows showed fairly well defined hypodense at the right ACA territory in CT brain

## References

- 1. Ghika J, Bogousslavsky J. Abnormal movements. In: Bogousslavsky J, Caplan L, eds. Stroke Syndrome. New York, NY: Cambridge University Press. 1995:91–101.
- 2. Alarcon F, Zijlmans JC, Duenas G, Cevallos N. Post-stroke movement disorders: report of 56 patients. J Neurol Neurosurg Psychiatry. 2004; 75: 1568–74.
- 3. Handley A, Medcalf P, Hellier K, Dutta D. Movement disorders after stroke. Age Ageing. 2009; 38: 260-66.
- 4. Marsden, CD, Obese JA, Zarranz JJ, Lang AE. The anatomical basis of symptomatic hemidystonia. Brain. 1985; 108:3–483.
- 5. Gastaut H. Semeiology of myoclonus and analytic nosology of myoclonic syndromes. Rev Neurol (Paris). 1968; 119:1—30.
- 6. Bancaud J, Bonis A, Trottier S, Talairach J, Dulac O. Continuous partial epilepsy: Syndrome and disease. Rev Neurol (Paris). 1982; 138: 803—14.
- 7. Ghika-Schmid F, Ghika J, Regli F, Bogousslavsky J. Hyperkinetic movement disorders during and after acute stroke: the Lausanne Stroke Registry. J Neurol Sci. 1997; 146: 109–16.
- 8. Krauss GL, Mathews GC. Similarities in mechanisms and treatments for epileptic and nonepileptic myoclonus. Epilepsy Curr. 2003; 3: 19–21.
- 9. Holtbernd, F, Eidelberg D. Functional brain networks in movement disorders. Current Opinion in Neurology. 1985: 25: 392-401.
- 10. Sawle, G. Movement disorders in clinical practice. Oxford: Martin Dunitz. 1999.
- 11. Ikeda A, Shibasaki H, Tashiro K, Mizuno Y, Kimura J. Clinical trial of piracetam in patients with myoclonus, nationwide multiinstitution study in Japan. The Myoclonus/Piracetam Study Group. Mov. Disord. 1996; 11: 691–700.

Manuscript Information: Received: March 10, 2018; Accepted: May 01, 2018; Published: May 15, 2018

Authors Information: Kavitha Andiappan; Lydia Abdul Latif

Department of Rehabilitation Medicine, 12<sup>th</sup> floor, Menara Selatan, University Malaya, Medical Center, 59100, Kuala Lumpur, Malaysia

**Citation:** Andiappan K, Latif A. Generalised myoclonus post-stroke and rehabilitation. A Case Report. Open J Clin Med Case Rep. 2018; 1408.

**Copy right statement:** Content published in the journal follows Creative Commons Attribution License (http://creativecommons.org/licenses/by/4.0). © **Andiappan K 2018** 

Journal: Open Journal of Clinical and Medical Case Reports is an international, open access, peer reviewed Journal focusing exclusively on case reports covering all areas of clinical & medical sciences.

Visit the journal website at www.jclinmedcasereports.com

For reprints and other information, contact editorial office at info@jclinmedcasereports.com