ISSN: 2379-1039

# "Stuck" in the Septum

# Ragesh Panikkath, MD

Department of Cardiology, Texas Tech University Health Sciences Center-SOM, Lubbock, TX, 79430, USA Email: ragesh.panikkath@ttuhsc.edu

### **Images**

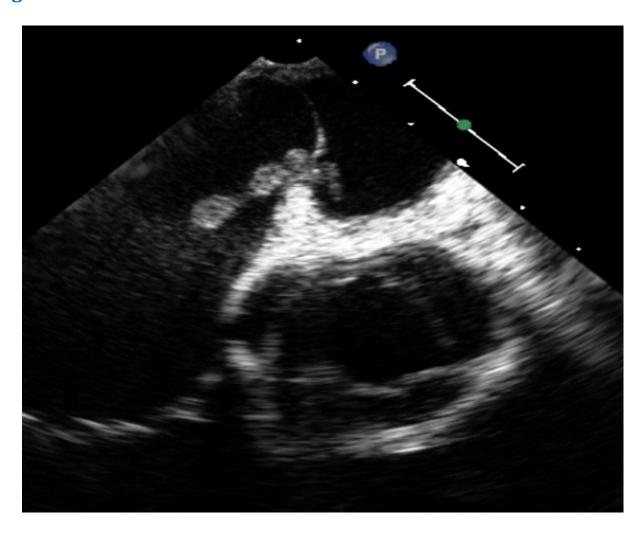

**Figure 1:** TEE showing the clot (white arrow) migrating from the right atrium to the left atrium across the PFO. The inter atrial septum is shown with the black arrow

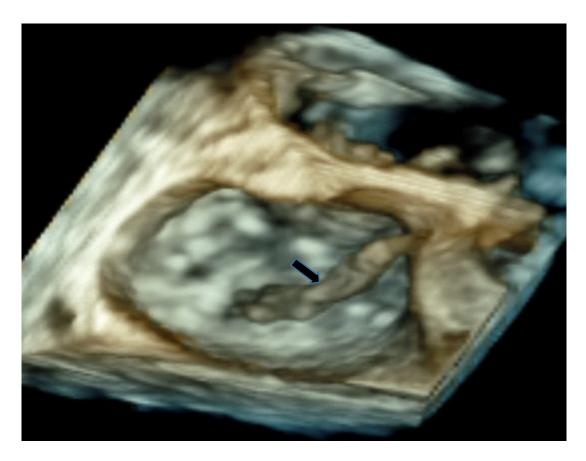

**Figure 2:** 3 D reconstruction image as seen from the superior aspect of the left atrium is shown. The thrombus is seen migrating across the interatrial septum through the PFO. Mitral valve is seen below

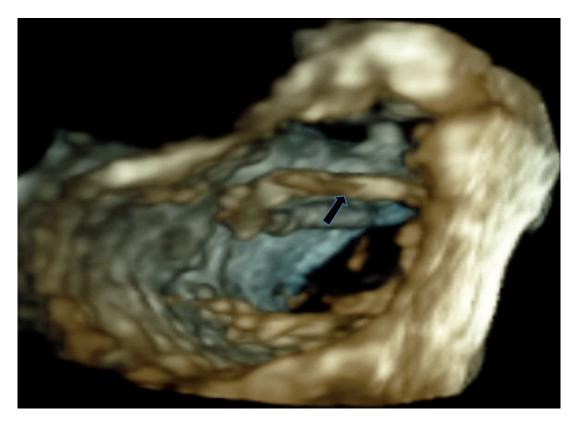

**Figure 3:** 3 D reconstruction of the right atrial aspect of inter atrial septum showing the thrombus (arrow) attached to it

## **Images Description**

A 60 year old woman was admitted with leg edema and shortness of breath. She was diagnosed with deep venous thrombosis of both lower extremities and pulmonary embolism. Her transthoracic echocardiogram showed a linear structure attached to the tricuspid valve and another one attached to the left atrial side of the atrial septum. Clinical examination was significant for the presence of a hard mass in her lower abdomen. Computerized tomography of the abdomen showed an ovarian mass with peritoneal metastasis. Cardiac metastasis from ovarian carcinoma was suspected. However transesophageal echocardiography (TEE) showed that the linear structure described above was a linear thrombus migrating across a patent foramen ovale. The structures attached to the tricuspid valve and the left side of interatrial septum were part of the same thrombus. TEE pictures of the above structure are shown in above figures. She was started on anticoagulation and chemotherapy for ovarian cancer. Patient did not develop symptomatic systemic embolism.

#### References

Theologou T, Tewari P, Pointon K, Mitchell IM. Pulmonary thromboembolism with floating thrombus trapped in patent foramen ovale. Ann ThoracSurg 2007;84(6):2104–6.

Manuscript Information: Received: June 06, 2015; Accepted: June 17, 2015; Published: June 19, 2015

**Authors Information:** Ragesh Panikkath, MD<sup>1</sup>; Deepa Panikkath, Md<sup>1</sup>

<sup>1</sup>Department of Cardiology, Texas Tech University Health Sciences Center-SOM, Lubbock, TX, 79430, USA

Citation: Panikkanth R, Panikkanth D. "Stuck" in the septum. Open J Clin Med Case Rep. 2015; 1016

**Copy right Statement:** Content published in the journal follows Creative Commons Attribution License (http://creativecommons.org/licenses/by/4.0). © **Panikkath R & Panikkath D** 

**Journal:** Open Journal of Clinical and Medical Case Reports is an international, open access, peer reviewed Journal mainly focused exclusively on the medical and clinical case reports.

Visit the journal website at www.jclinmedcasereports.com

For reprints & other information, contact editorial office at info@jclinmedcasereports.com